

- Optimal location for refractive correction
- The toughest tissue within the eye

Phakic, Aphakic and Trauma

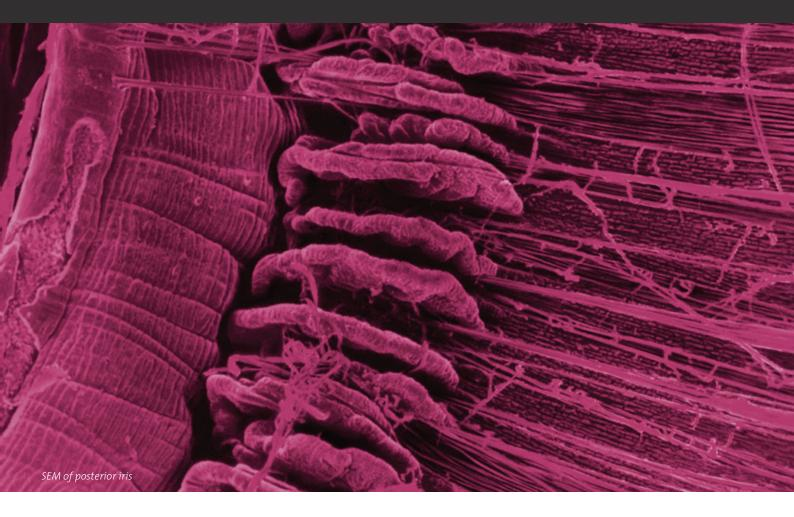





### Iris structure

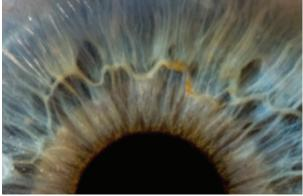

The mid-peripheral iris follows the same radial

This pattern of tissues allows the clips of the pattern as the vascular and nerve system of the eye. Artisan/Artiflex to "weave" into the tissue. Photo: Dr Chazalon

## **Iris Anatomy**

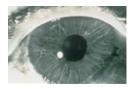

// Vascular supply Arterial inflow & venous backflow - Radially oriented terminal end-arteries -No connection between individual end-arteries.



#### // Nerve system

Nerve system runs parallel to the vascular supply -No nerve / vascular damage caused by iris fixation of Artisan/ Artiflex.

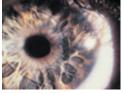

// Pigment layer Blue eyes: deep brown pigment on rear iris surface only.



### // Post removal Artisan After 6 yrs. in eye

No sign of pigment loss at rear side of the iris at the sites where Artisan was clipped.

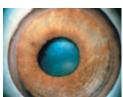

Brown eyes: deep brown pigment on rear iris surface + pigment within the iris stroma.

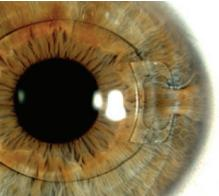

## Why the Iris?

// Iris is the "toughest" tissue within the eye - today many ophthalmologists cut iris tissue to reduce glaucoma, and more routinely ophthalmologists stretch the iris during cataract surgery to enhance visualization. The iris is a resilient tissue.

// Pigmented tissue in nature is usually associated with being "tough"
- think of the bark on a tree - it is the tough outer "tissue" of the tree that protects the inner "white meat" of the tree. Pigmented tissue in nature is usually long-lived and resilient.

// When we die and start to decompose, the iris will be the longest maintained tissue in the eye.

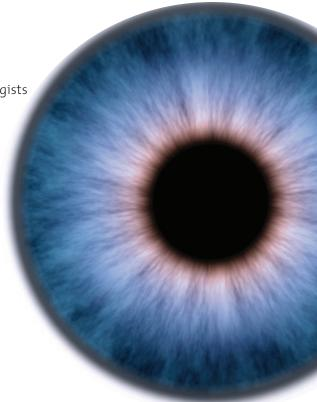

## Iris fixated IOL history not all "iris" IOLs are/were created equal

# // Iris-fixated IOLs were developed as an alternative to reduce the occurrence of the problems that arose from angle fixated IOLs

 The 1950s saw several designs: iris sphincter with anterior and posterior loops. These lenses led to progressive complications and use was abandoned, because they rested / were fixed on highly mobile lens sphincter.



• Dr. Jan Worst designed the "iris claw" concept in 1978 as an aphakic lens. Making mid-peripheral fixation ideal for placing an IOL.

NOTE: iris freckle does not move with pupil dilation; Making mid-peripheral fixation ideal for placing an IOL.

#### // Artisan/Artiflex enduring technology

- Claw fixation method has not changed since the introduction.
- Artisan/Artiflex claws have a fine slot to capture or enclavate a small knuckle of mid-peripheral iris that is virtually immobile.
- Artisan/Artiflex optic is bridged over the mobile iris and pupil.
- Artisan/Artiflex will NOT rotate or tilt.
- Use of a small portion of iris for fixation has proven to create no clinical trauma.

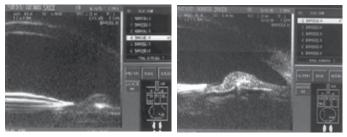

"Iris Bridge" protects the endothelium

## ARTISAN°/ARTIFLEX° - Enduring

Proven to be one of the world safest, most effective IOL designs, with the broadest applications of any IOL - Phakic, Secondary/Aphakic and Trauma

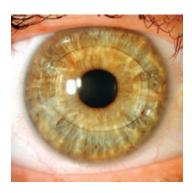

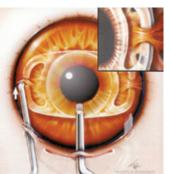

- The Artisan/Artiflex concept has the longest design history which is still in use.
- The Artisan/Artiflex corrects hyperopia, myopia, and astigmatism, and is used routinely for aphakic, secondary and trauma implantations.

## Endothelial cell **HEALTH** with ARTISAN<sup>®</sup>/ARTIFLEX<sup>®</sup>



- Cataract surgery, and all corneal incisions (laser or knife), will damage/re-model endothelial cells (see matrix of peer review data).
- Manipulation of instruments, and IOLs, during cataract surgery, do not cause un-due concern with endothelial cell loss, and so it is with the Artisan lens careful insertion is key to endothelial health.
- With age, the number of cells decreases at a rate of 0.6% per year after age 18. This means that after 10 years, a loss of approximately 6% could be found\*.
- In a 10 year, peer reviewed\*\* Artisan study, no endothelial cell loss of this magnitude was found. The data demonstrates there is **no significant long-term corneal endothelial cell loss over time.**
- No correlation was found between endothelial cell loss at 10 years and the preoperative anterior chamber depth, which supports the hypothesis that an anterior chamber depth of at least 3.0 mm is an adequate safety measure for the implantation of Artisan.

Bourne WM, Nelson LR, Hodge DO. Central corneal endothelial cell changes over a ten-year period. Invest Ophthalmol Vis Sci 1997;38:779-82

\*\* Tahzib NG, Nuijts RM, Wu WY, Budo CJ. Long-term Study of Artisan Phakic Intraocular Lens Implantation for the Correction of Moderate to High Myopia; Ten-Year Follow-up Results. Ophthalmology 2007; 14(6):1133-42

0

### ARTISAN®/ARTIFLEX® vs. ICL & Standard Cataract

#### Annual Endothelial cell loss

	ARTISAN/ARTIFLEX	ICL	Cataract surgery
Annual Endothelial cell loss	Only studies with > 50 eyes of Myopia, Toric showed 1.18% loss <sup>1</sup>	Only studies with > 50 eyes of Myopia for ICL showed 1.19% loss <sup>1.</sup>	2.5% per year for at least 10 years after surgery, even without a lens implant <sup>3</sup>
Sizing	One size fits all eyes exactly	4 sizes – fits no eye exactly	Sulcus issues
Centration	Surgeon's choice	Anatomy decides	NA
Toric stability	Does not rotate or tilt, after 24hr good vision <sup>5.</sup>	Can rotate and tilt and long visual recovery <sup>6.</sup>	NA
Incision size	3.2 / 5.2 / 6.2 mm	3.2 mm	1.8 mm - 3.5 mm
Clinical history	25 yrs. fixation method has been unchanged	15 yrs design changed 5 times to address complications	NA
Control of lens position	Easy to confirm	Difficult to confirm	Difficult
Main concern with design	Surgical learning curve, requires millimeters of clearance	Sizing, centration, limited clearance in sulcus - only microns of clearance in sulcus	Capsule/sulcus issues

1. Data on file at OPHTEC bv: ARTISAN® and ARTIFLEX® Phakic IOLs:Clinical Evidence Continues to Support Biocompatibility and Design Features. Comprehensive overview of literature: Endothelial cell change after Artisan/Artiflex implantation 3. http://www.fda.gov/ohrms/dockets/ac/04/briefing/4026b1\_FDA%20SUMMARY.FINAL1. htm 4. Bourne WM, Nelson LR, Hodge DO. Central corneal endothelial cell changes over a ten-year period. Invest Ophthalmol Vis Sci 1997;38:779-82 5. Tehrani M, Dick HB, Schwenn O, Blom E, Schmidt AH, Koch HR. Postoperative astigmatism and rotational stability after artisan toric phakic intraocular lens implantation. J Cataract Refract Surg. 2003 Sep;29(9):1761-6. 6. Mori T, Yokoyama S, Kojima T, Isogai N, Ito M, Horai R, Nakamura T, Ichikawa K. Factors affecting rotation of a posterior chamber collagen copolymer toric phakic intraocular lens. Cataract Refract Surg. 2012 Apr;38(4):568-73

### ARTISAN®/ARTIFLEX® vs. ICL - Diopter Ranges

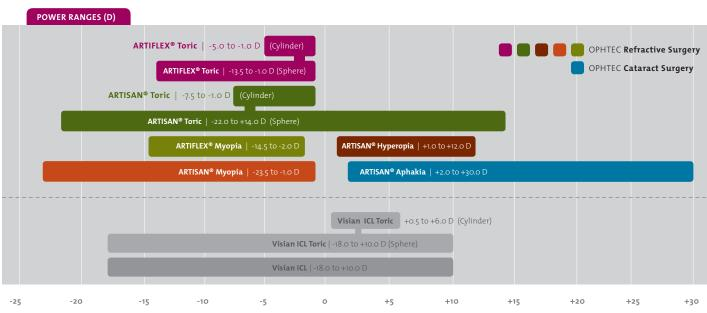

Diopter ranges, according to 2016 publications

### What is Quality of Vision? All "20/20 vision" is not equal - Why?

#### Loss of contrast

0

Usually caused by light scatter through refractive medium. The bottom lines on both reading charts below are 20/20 vision, but it is obvious that quality of vision is different between the 2 charts.



### A retrospective study\* was performed comparing Optical Quality of Iris fixated Phakic IOL versus Sulcus Fixed Phakic IOL

#### Objective

With a validated objective tool, determine the differences in quality of vision (Optical Scatter Index (OSI)) for two different Phakic IOLs.

#### Conclusion

This study showed the iris fixated Phakic IOL produced the best quality of vision in all patients, and in some patients with sulcus fixated Phakic IOL the quality of vision was degraded equal to a + 3 cataract. \* Pending publication; Dr. Lee, Korea

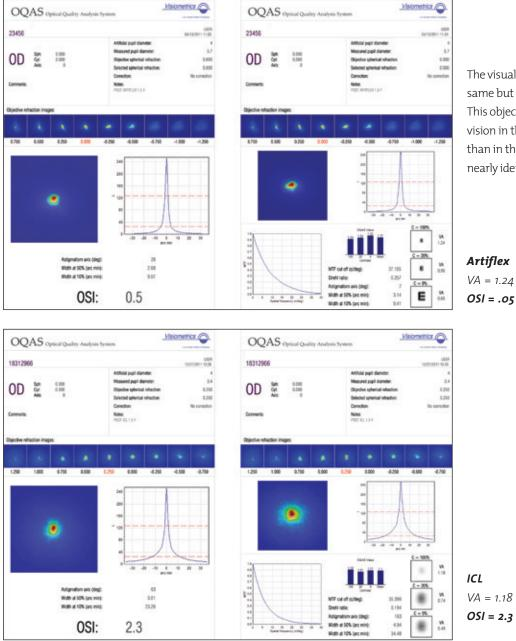

The visual acuity in these patients are nearly the same but the Quality of vision is very different. This objective data (OSI) shows the Quality of vision in the Artiflex is nearly 4 times better than in the ICL, even with visual acuities that are nearly identical.

## Accommodation and Phakic IOLs

#### **ARTISAN / ARTIFLEX**

In a 3 year post-op multicenter peer review study the distance between the posterior surface of the Artisan/Artiflex and anterior surface of the crystalline lens was measured during accommodation.  $^{\prime\prime}$ 

The study proved the distances remained constant with accommodation - this suggests that the iris diaphragm and crystalline lens act as a unit and move forward. $^{1)}$ 

ACD decreases with accommodation as a result of the forward movement of the iris diaphragm and crystalline lens. With the Artisan/Artiflex no measurement was found less than 2.0 mm at any point in the examination, which is considered the limit of safety for the corneal endothelium.<sup>1)</sup>

## ARTISAN / ARTIFLEX allows natural accommodation to continue with age

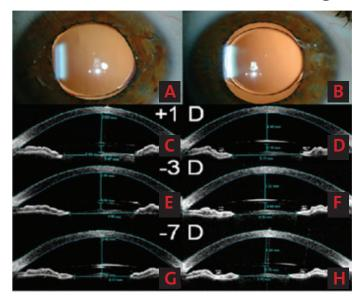

Figure 1. Clinical photographs showing ARTISAN PIOL (A) and ARTIFLEX PIOL (B) positioned in the anterior segment. C and D: Visante OCT of the same patient with relaxed accomodation. Note the calipers (blue lines) used for anterior segment measurements.

*E* and *F*: Visante OCT of the same patient with -3.0 D of accomodation.

*G* and *H*: Visante OCT of the same patient with -7.0 D of accomodation.

A main concern with all Phakic IOL is how they will interact with anterior segment structures (mainly anterior chamber angle, ciliary sulcus space, corneal endothelium, and crystalline lens). Modifications in the anterior segment can occur during accommodation and throughout life, and could predispose patients to premature cataract formation as they age, and/or limit the eyes ability to accommodate. With every diopter of accommodation the anterior pole of the crystalline lens moves forward 30µ.<sup>1)</sup>

#### ICL

When we consider ICL sizing we usually think about width and not depth of sulcus. The ICL has very critical distance tolerances - consider the ICL's ability to block the natural lens ability to accommodate. The depth of the sulcus space shrinks as we age an ICL that "fits" at 30 years old may not fit at 50 years old.

The ICL sizing criteria allows only microns of tolerance before problems can occur. The space allowance in the sulcus is very "tight".

As the ICL will be located so close to the natural lens, some hesitation, with respect to the patient's age would be wise. The natural lens grows with age and may contact the ICL in time. In young patients during accommodation the natural lens will move forward and risk to come into contact with the ICL. The ICL may even inhibit the patient's ability to accommodate. Contact of the ICL with the natural lens may therefore cause early cataract formation.

<sup>1</sup> José Luis Güell, MD, Merce Morral, MD, Oscar Gris, MD, Javier Gaytan, MD, Maite Sisquella, Opt, Felicidad Manero, MD Evaluation of Artisan and Artiflex phakic intraocular lenses during accommodation using Visante Optical Coherence Tomography. Journal of Cataract and Refractive Surgery 2007; 33(8): 1398-1404.

### **ARTISAN**<sup>°</sup> Aphakia

0

## The ideal IOL for implantation in patients with aphakia without capsular support.

Based on the long term experience of iris fixation, the ARTISAN<sup>®</sup> Aphakia IOI is a predictable, safe, high precision implant.



Solve the problem; See the solution

### Features & Benefits

- Iris Fixation
- One size fits all
- Long term clinical experience
- Predictable, reliable, stable
- Also fit for retropupillary fixation
- Long term safety



Versatility; AC or PC fixation

### // Specifications

ARTISAN® /	Aphakia IOL	Material	Total Ø	Body Ø	A-Constants*	AC Depth	Dioptric Powers
Aphakic IOL Model 205		PMMA	8.5 mm	5.4 mm	Anterior chamber: Ultrasound: 115.0 Optical: 115.7 (SRK T) Retropupillary: Ultrasound: 116.8 Optical: 116.9 (SRK T)	3.3 mm	2.0 D to 30.0 D (1.0 increments) 14.5 D to 24.5 D (0.5 increments) Contact OPHTEC for cylinder correction

\*See www.ophtec.com for more IOL constants

### Artisan Aphakic Benefits Matrix

Aphakic, Trauma, Complications

	Artisan	Angle Supported lens	Sclera sutured PC IOL
Time	10-20 minutes	10-20 minutes	20 to 60+ minutes
Safety	Complications limited to technique	Angle related complications	Sutures can erode and refraction unstable
Outcomes	Excellent, predictable	Angle related complications	Refraction not predictable, lens tilt, hemorrhage and secondary glaucoma
Clinical History	30+ years	Removed from many markets	30+ years
Toric option	Yes	No	No
Suturing of IOL required	No	No	Yes
Surgical technique	Easy	Easy	Complicated and extensive
Fixation options	Iris	Angle	Sclera, sulcus, iris

#### Artisan lenses are used in case of certain complications when PC lenses cannot be used:

- Insuffient support of the capsular bag
- Loss of capsular bag

#### Trauma

#### Secondary pathologies:

- Marfan's Syndrome
- Pseudoexfoliation
   Concentral seteration
- Congenital cataractWeill-Marchesani
- Homocystinuria

### **ARTISAN**<sup>°</sup> Myopia and Hyperopia

### ARTISAN<sup>®</sup> Myopia; first FDA approved Phakic IOL worldwide (2004)

ARTISAN<sup>®</sup> has passed the test of time by filling the need for those who seek a predictable and stable solution for the surgical correction of myopia, hyperopia and astigmatism.



### Features & Benefits

- Iris Fixation
- Reversible treatment
- Predictable , reliable, stable, versatile
- Optimal clearance from vital tissues
- Various optical zone sizes
- Long term safety

### // Specifications

ARTISA	AN <sup>®</sup> PIOLs	Material	Total Ø	Body Ø	Dioptric Powers
ARTISAN® Myopia 5.0 mm Model 206		PMMA	8.5 mm	5.0 mm	-1.0 D to -23.5 D (0.5 increments)
ARTISAN® Myopia 6.0 mm Model 204		PMMA	8.5 mm	6.0 mm	-1.0 D to -15.5 D (0.5 increments)
ARTISAN® Hyperopia 5.0 mm Model 203		PMMA	8.5 mm	5.0 mm	+1.0 D to +12.0 D (0.5 increments)

### **ARTIFLEX**<sup>®</sup> Myopia

### **Next Generation of Iris Fixated IOLs**

ARTIFLEX® has a foldable lens body thus permitting a small incision. ARTIFLEX® offers a better predictability and faster recovery.



### Features & Benefits

#### Iris Fixation

- One size fits all
- Small incision, 3.2 mm; Controlled folding and unfolding
- Reversible treatment
- Aspherical edge design
- Optimal clearance from vital tissues
- Large optical zone

### // Specifications

ARTIFLEX®	<sup>®</sup> Myopia PIOL	Optic Material	Haptic Material	Total Ø	Body Ø	Dioptric Powers
ARTIFLEX® Myopia Model 401		Polysiloxane	PMMA	8.5 mm	6.0 mm	-2.0 D to -14.5 D (0.5 increments)

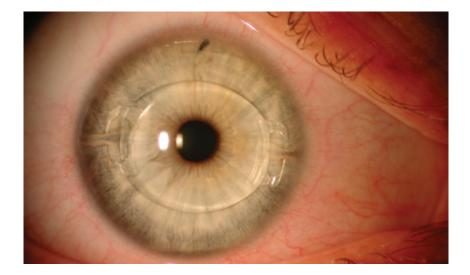

### **ARTISAN<sup>°</sup> / ARTIFLEX<sup>°</sup>** Toric

### Only Artisan / Artiflex Toric doesn't allow any rotation

The ARTIFLEX® Toric PIOL is the latest extension of the successful ARTISAN® concept. It combines a spherical and cylindrical correction for low, moderate and high myopic eyes. The flexibility, extensive history and biocompatibility *- longer than any other foldable material -* of the silicone optic enables implantation through a small incision, which results in almost no induced astigmatism as well as a fast recovery.



Features & Benefits: NO postop rotation

### // Specifications

ARTISAN <sup>®</sup> Toric PIOL		Material	Total Ø	Body Ø	Dioptric Powers
ARTISAN Toric PIOL o°		PMMA	8.5 mm	5.0 mm	Cylinder: -1 to -7.5 Sphere: -22.0 to +14.0 D
ARTISAN Toric PIOL 90°		PMMA	8.5 mm	5.0 mm	Sphere: -22.0 to +14.0 D (0.5 increments)

ARTIFLEX <sup>®</sup> Toric PIOL		Optic Material	Haptic Material	Total Ø	Body Ø	Dioptric Powers
ARTIFLEX Toric PIOL o°		Polysiloxane	PMMA	8.5 mm	6.0 mm	Cylinder: -1.0 to -5.0
ARTIFLEX Toric PIOL 90°		Polysiloxane	PMMA	8.5 mm	6.0 mm	Sphere: -1.0 D to -13.5 D (0.5 increments)

### **ARTISAN<sup>°</sup> / ARTIFLEX<sup>°</sup>** Instruments





### ARTISAN<sup>®</sup> / ARTIFLEX<sup>®</sup> Instruments VACUFIX<sup>TM</sup>

### Exact amount of tissue every time

#### Creates perfect reproducible "iris bridge"

An enclavation system for the Artisan and Artiflex (Toric)(P)IOLs using the vacuum of your phaco machine to grasp a fold of iris tissue. The VacuFix consists of two disposable handles, one for the right side and one for the left. This will allow an optimal positioning and centration of the (T)(P)IOLs. The VacuFix tip with aspiration hole creates a perfect "iris bridge" with a controlled and reproducible amount of iris tissue. **Precision** for you and your patient is the key benefit, especially in toric Artisan/Artiflex surgery. For Artisan Aphakia cases the VacuFix adds **convenience**, as this system allows an easier grasp of iris tissue.

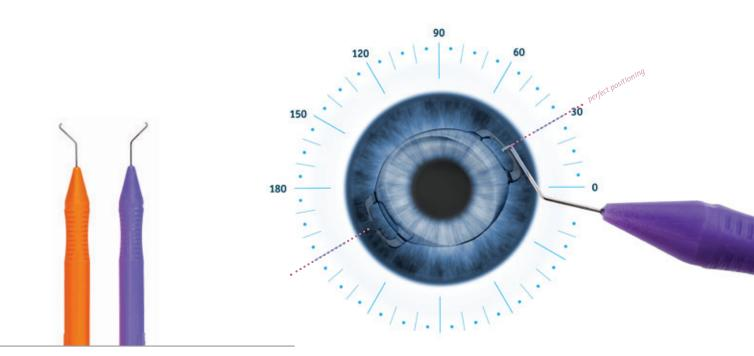

### // One System Fixates All

### Cataract Surgery

ARTISAN<sup>®</sup> Aphakia IOL

### Refractive Surgery

ARTISAN® Myopia, Hyperopia & Toric PIOL; ARTIFLEX® Myopia & Toric PIOL

### // Main Features & Benefits

- Vacuum enclavation for best positioning and centration of the (toric) (P)IOLs
- The VacuFix tip with aspiration hole creates a perfect "iris bridge"
   Fixed and reproducible amount of iris tissue
- Preformed curved tip of the VacuFix makes it easy to reach the enclavation site
- The VacuFix is compatible with all phaco machines

## SURGICAL PROCEDURE **ARTISAN® PHAKIC IOLs** with VacuFix<sup>m</sup> and Enclavation Needle



1. Perform a main incision 0.1 mm larger that the optic diameter of the lens



4. Introduce the lens into the anterior chamber

### // VacuFix™



8. Introduce the VacuFix through the paracentesis and make sure the hole of the VacuFix is placed underneath the slot of the claw. Create vacuum

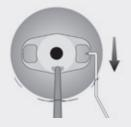

10. Lift the VacuFix through the inferior claw and pull the Vacu-Fix with the iris fold through the slot of the claw



2. Constrict the pupil; then introduce viscoelastic material, sodium hyaluronate (e.g. ArtiVisc or ArtiViscPlus)



5. Add some viscoelastic material on top of the lens

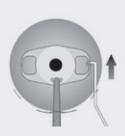

9. Move the VacuFix with the occluded iris forward to the inferior part of the claw

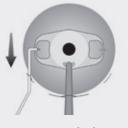

11. Repeat the lens fixation to the iris on the other side



3. Make paracenteses at 10 and 2 o'clock, pointing towards the fixation site. 1.2 mm (Enclavation Needle) 1.5 mm (VacuFix<sup>M</sup>) (In case of an Enclavation Forceps make two paracenteses 2.0-2.5 mm at 3 and 9 o'clock directed to the pupil)





6. Rotate the lens into the horizontal position

7. Center the lens on the pupil; grasp the lens at the edge of the optic

### // Enclavation Needle

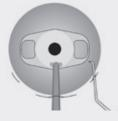

8. Introduce the Enclavation Needle through the paracentesis

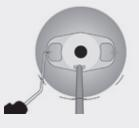

10. Repeat the lens fixation to the iris on the other side

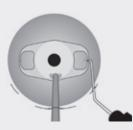

9. Make a "snow ploughing" movement by moving the Enclavation Needle downward and forward at the same time, creating a fold of iris tissue just under the claw of the lens



11/12. Make a peripheral iridotomy (or iridectomy), remove the viscoelastic material and close the main incision

\*see www.ophtec.com for the Artisan Aphakic POSTERIOR CHAMBER (or RETROPUPILLARY) procedure.

### SURGICAL PROCEDURE ARTIFLEX® with VacuFix<sup>™</sup> and Enclavation Needle



1. Make paracenteses at 10 and 2 o'clock, pointing towards the fixation site

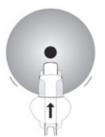

7. Irrigate the lens with saline; introduce the lens into the anterior chamber with the Insertion Spatula

### // VacuFix™



2. Constrict the pupil; then introduce viscoelastic material, sodium hyaluronate (e.g. ArtiVisc or ArtiViscPlus)



8. Retract the Insertion Spatula; use a forceps to exert counter pressure



3. Perform a main incision of 3.2 mm



9. Add some visco on top of the lens and rotate the lens into the horizontal position

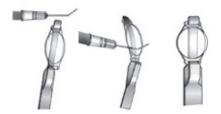

4-6 Attach the Artiflex PIOL to the Insertion Spatula



10. Center the lens on the pupil; grasp the lens at the superior claw with the Artiflex Holding Forceps

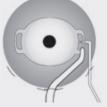

11. Introduce the VacuFix through the paracentesis and make sure the hole of the VacuFix is placed underneath the slot of the claw; create vacuum

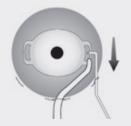

13. Lift the VacuFix through the inferior claw and pull the VacuFix with the iris fold through the slot of the claw

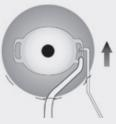

12. Move the VacuFix with the occluded iris forward to the inferior part of the claw

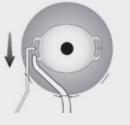

14. Repeat the lens fixation to the iris on the other side

### // Enclavation Needle

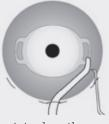

11. Introduce the Enclavation Needle through the paracentesis

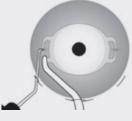

13. Repeat the lens fixation to the iris on the other side

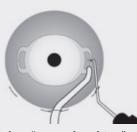

12. Make a "snow ploughing" movement by moving the Enclavation Needle downward and forward at the same time, creating a fold of iris tissue just under the claw of the lens



14/15. Make a peripheral iridotomy (or iridectomy). remove the viscoelastic material and close the main incision



### SURGICAL PROCEDURE **ARTISAN® APHAKIA** Anterior fixation



1. Create a main incision which is 0.1 mm larger than the body diameter of the lens. The main incision should be at 90 degrees from the intended enclavation axis.



2. Constrict the pupil; then introduce viscoelastic sodium hyaluronate viscoelastics such as ArtiVisc<sup>®</sup> or ArtiVisc Plus<sup>®</sup>.



3. Make a paracentesis of 1.2 mm (Enclavation Needle) or 1.5 mm (VacuFix<sup>™</sup>) on each side of the main incision site.



4. Coat the IOL with viscoelastic prior to implantation to facilitate easy passing through the main incision.



5. Introduce the IOL into the anterior chamber through the main incision in a vertical orientation using the ARTISAN® Implantation forceps.



6. Rotate the lens 90 degrees and align with the enclavation axis using the ARTISAN® Lens Manipulator.



7. Bring the Artisan implantation forceps through the main incision, firmly grasp the IOL at the center of the optic and choose a side of the lens to enclavate. Center the IOL with the pupil.

### // VacuFix<sup>™</sup> See settings



8. Introduce the VacuFix through the paracentesis and make sure the hole of the VacuFix is placed underneath the slot of the claw. Create vacuum.

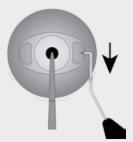

10. Lift the VacuFix through the inferior claw and pull the VacuFix with the fold of iris tissue through the slot of the claw.

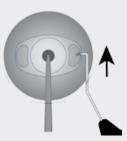

9. Move the VacuFix with the occluded iris forward to the inferior part of the claw.

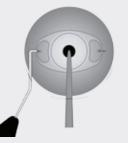

11. Repeat the lens fixation to the iris on the other side.

### // Enclavation Needle



8. Introduce the Enclavation Needle through the paracentesis.

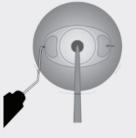

10. Repeat the lens fixation to the iris on the other side.

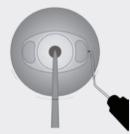

9. Make a "snow ploughing" movement by moving the Enclavation Needle downward and forward at the same time, creating a fold of iris tissue just under the claw of the lens.

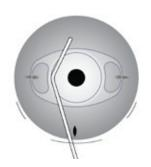

<sup>11/12.</sup> Make a peripheral iridotomy (or iridectomy), remove the viscoelastic material and close the main incision.

## SURGICAL PROCEDURE **ARTISAN APHAKIA**®

### **Retropupillary or Posterior fixation**



1. Create a main incision which is 0.1 mm larger than the body diameter of the lens. The main incision should be at 90 degrees from the intended enclavation axis.



2. Inject a sufficient amount of high viscosity viscoelastic to maintain anterior and posterior chamber depth. Do not consrict the pupil.

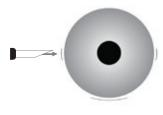

3. Make a paracentesis of 1.2 mm on either side of the intended main incision site. The paracenteses must be in line with the haptics.



4. Invert (upside down) the IOL before insertion into the eye. Coat the IOL with viscoelastic prior to implantation to facilitate easy passing through the main incision.



5. Introduce the IOL into the anterior chamber through the main incision in a vertical orientation using the ARTISAN Implantation forceps.



6. Rotate the lens 90 degrees and align with the enclavation axisusing the Artisan Lens Manipulator.



7. Bring the Artisan implantation forceps through the main incision, firmly grasp the IOL at the centre of the optic.

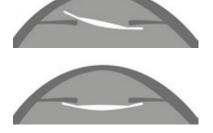

8. Carefully move the IOL through the non-constricted pupil.



9. Move the IOL upwards against the iris to facilitate enclavation and choose a side of the lens to enclavate.



10. Insert a cannula (for example 25 G) through one of the paracenteses, while securely holding the optic with the implantation forceps.



11. Sufficient iris tissue must be placed through the haptic slot to ensure adequate lens stability



12. Repeat the previous steps at the other side of the lens. Make sure the lens is well centered and verify the amount of iris tissue which is enclavated.



13. Perform an iridotomy or iridectomy outside the periphery of the IOL. Remove all viscoelastic from the eye. Also flush out viscoelastic from underneath the IOL and close the main incision.

### ARTISAN° / ARTIFLEX° Overview

### Avoiding and Managing Complications;

Patient Selection Criteria - Proper Enclavation

#### All refractive procedures have a common concept: **Careful patient selection criteria are critical to successful outcomes.**

The ARTISAN/ARTIFLEX, like all refractive procedures, has "rules" to ensure success. We present here a consolidation of critical measurements. For a more comprehensive discussion please review the Ophtec Training Manual.

Additionally, with refractive procedures, like with all surgical procedures, complications can happen. How to manage these is most important. We also address adverse events that could happen.

#### ARTISAN

#### Endothelial health

Minimum preoperative anterior chamber depth is 3.0 mm from epithelium, based on a minimum critical distance of 1.0 mm. (reference to critical distance tables in Ophtec Training Manual).

### Minimum preoperative endothelial cell density (ECD)

depending	on	patient	age:	
	~			

< 25 years of age	2800 cells/mm²;
26 to 30 years of age	2650 cells/mm²;
31 to 35 years of age	2400 cells/mm²;
36 to 45 years of age	2200 cells/mm²;
> 45 years of age	2000 cells/mm²;

In order to assess the safety of the lens over time, patients should be examined 6 months after surgery and subsequently once a year. The follow-up examination should include monitoring of endothelial cell counts. Follow-up frequency should be increased to once every six months in case the decrease in cell count exceeds the physiological norm or when anterior chamber measurements show that the anterior chamber is becoming shallower due to developing cataracts. Patients should also be instructed not to rub the eye.

#### Achieving good visual outcome

- Accurate determination of preoperative refraction is crucial for achieving good refractive outcomes.
   A clinically significant difference between cycloplegic and manifest refraction is a contraindication.
- Pupil sizes in scotopic conditions should be ≤ body size of PIOL + 1.0 mm to reduce the risk of glare and halos.

#### Avoiding complications

An abnormally cone-shaped, bulging iris (typical for hyperopic eyes) is a contraindication, as it can cause formation of synechiae. For a complete overview of indications, contraindications and surgical technique see Ophtec Training Manual.

#### ARTIFLEX

#### Endothelial health

Minimum preoperative anterior chamber depth is 3.2 mm from epithelium, based on a minimum critical distance of 1.3 mm.

### Minimum preoperative endothelial cell density (ECD) depending on patient age:

on patient agei	
< 25 years of age	2800 cells/mm²;
26 to 30 years of age	2650 cells/mm²;
31 to 35 years of age	2400 cells/mm²;
36 to 45 years of age	2200 cells/mm²;
> 45 years of age	2000 cells/mm²;

In order to assess the safety of the lens over time, patients should be examined 6 months after surgery and subsequently once a year. The follow-up examination should include monitoring of endothelial cell counts. Follow-up frequency should be increased to once every six months in case the decrease in cell count exceeds the physiological norm or when anterior chamber measurements show that the anterior chamber is becoming shallower due to developing cataracts. Patients should also be instructed not to rub the eye.

#### Achieving good visual outcome

- Accurate determination of preoperative refraction is crucial for achieving good refractive outcomes. A clinically significant difference between cycloplegic and manifest refraction is a contraindication.
- Pupil sizes in scotopic conditions should be ≤ 7.0 mm to reduce the risk of glare and halos.

#### Avoid complications

- Select patient with flat irises. A convex, bulging or volcano shaped iris is a contraindication, as it can cause formation of deposits or synechiae.
- A correct surgical technique has to be used in order to avoid deformation of the PMMA haptics.

#### If deposits on the optic surface appear

Non-pigment deposits can be observed in a small percentage of patients – the exact reasons have not been established as this occurs rarely and follows no distinct pattern. The deposits are random and can appear in only one of the patient's eyes and not in the fellow eye.

The deposits are usually observed between one and three months postop and slowly diminish after this period. There are no more deposits observed after one postoperative year, even in cases that were not treated with corticosteroids. The discussions among the researchers suggest the probable cause of this phenomenon to be friction between the posterior lens surface and the iris, along with an implantation technique that is more difficult than that of the ARTISAN lens. However we have not been able to confirm the root cause due to very limited occurrence and randomness.

### *The following conclusions/guidelines were elicited from these discussions:*

- Eyes with a shallow ACD (<3.2mm) should be avoided. It is additionally of great importance that the iris is flat. Eyes with a convex, bulging or volcano shape must definitely be avoided. It is also advised that the pre-op examination techniques such as Scheimpflug photography or a OCT scan should be used. Unfortunately, it seems that not every suitable ARTISAN candidate is automatically a suitable ARTIFLEX candidate as well. Also, the iris of patients with myopia is not always evenly flat.
- 2. Excessive manipulation during surgery can lead to more deposits, but taking the learning curve of the technique into account, this should improve after a number of implantations. Enclavating an iris fold that is too large in the claw should be avoided. A large fold causes the lens to adhere more tightly to the iris. Use of the VacuFix will ensure the exact amount of iris tissue is enclavated every time.
- 3. Administration of preventative corticosteroids should be started after the implantation. This treatment must be maintained for four weeks. A schedule is cited here below. Some doctors administer a depo injection at the end of the implantation procedure.

#### ARTIFLEX postoperative medication:

#### Antibiotics:

1 drop of topical antibiotics 3 times daily during the first postoperative week, gradually reduced during 2 weeks.

#### Corticosteroids:

1 drop of strong-working topical steroids (for example, dexamethasone or fluormetholon) 3 times daily during the first four postoperative weeks. A peroperative depo injection of Depo-Medrol is optional.

*To prevent excessive eye pressure:* Diamox or Betagan as needed.

In the event that a patient does develop deposits that impede vision, the doctor can treat the deposits with a brief course of corticosteroid treatment. This should cause the deposits to quickly disappear and the vision to recover.

If the deposits do return or do not disappear, a re-enclavation should be considered. In some cases, this has been known to stop these returning symptoms. If the symptoms do not stop and continue to return, this can lead to an explantation.

### How to properly Enclavate the iris



Notice that the "claws" are perfectly aligned.



**PROPER technique:** Enclavate iris tissue by bringing the iris tissue through the opposite "claw" from forceps



**INCORRECT technique:** DO NOT enclavate the iris where the forceps is being held





See damage caused by incorrect enclavation

## Surgeon Testimonials



### Dr I. Ahmed, Canada

"The iris claw permits stable fixation of the lens, performed in a very efficient manner with minimal tissue manipulation or suture requirement"



### Dr Chul Myong Choe, South Korea

"I have implanted over 10.000 ArtiLens PIOLs and keep on going. The satisfaction comes from my patients. Nearly all of my patients thank me for giving them a new life"



### Dr S. Fukuoka, Japan

"The ARTISAN® and ARTIFLEX® lenses are especially reliable to use in cases with astigmatism because the IOLs can be fixated stable on the iris without rotation"



#### Dr V. Ghanem, Brazil

"I decided to have Artisan lenses implanted in my own eyes. Today having experienced the patient position makes me feel even more confident about using Artisan lenses."



### Dr J.L. Güell, Spain

"Our 5 year experience with the ARTIFLEX® has been extremely positive, being the earlier refractive rehabilitation the main advantage over the rigid model. Hopefully, the long term (10/15 year) safety data will be as good as the one that we have had with the PMMA implant"



### Dr Huang Wei Jen, Taiwan

"Once I trusted that the results were very good, I jumped at the opportunity of using ARTISAN® and, about a year ago, ARTIFLEX®"



### Dr L. Izquierdo, Peru

"The Artisan/Artiflex lens is the most proven Phakic IOL platform in the world that I trust to use for my patient"



### Prof. Cheon-Ki Joo, South Korea

"I can observe the whole aperture of the lens in the patient's eye during the follow up period. So, I understand a patient's condition completely. I think it would be the main advantage of the iris claw phakic IOL compared with a posterior chamber phakic IOL"



### Dr M. Landesz, The Netherlands

" The ARTIFLEX® has the same 'wow-effect' one day postoperative as the lasik has"



### Dr R. Moreno, Chile

"The Artiflex Lens has very good refractive predictability and rapid visual recovery. Its rotational stability make it very safe for toric correction. Also, there is no problem with the sizing of its length"



### Dr R. Ruiz Mesa, Spain

"With the ARTIFLEX® Toric Lens and its option to be implanted through only 3 mm, at last I've found a phakic lens, which I have long needed for my patients: guaranteeing ease of procedure, rapid visual recovery and especially, safety of rotational stability independent of the calculation"



### Dr R. Spirig, Switzerland

"ARTIFLEX<sup>®</sup> implantation is absolutely astigmatism neutral. The ARTIFLEX<sup>®</sup> can therefore be implanted not only in cases with high myopia, but also in cases with low myopia, where it is especially important to avoid any surgery-induced astigmatism. We experienced a very high degree of satisfaction in this group of patients who prefer to have refractive surgery with a reversible procedure rather than with a Lasik method"

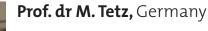

"Due to my many years of experience in the pathology of intraocular lenses, I consider the iris fixation as a minimal traumatic fixation option in the phakic eye. With proper fixation, "sizing the IOL" is never a problem, unlike chamber-angle or posterior chamber intraocular lenses. Visual rehabilitation can be achieved very quickly and safely with the ARTIFLEX® IOL."



Use QR code or visit www.youtube.com/ophtecbv

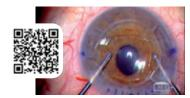

#### ARTISAN Aphakia, the ideal IOL for secondary implantation By Dr.J.L. Güell

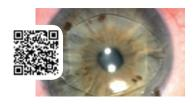

**ARTISAN PIOL implantation technique** By Dr C. Budo

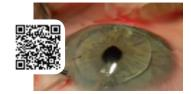

**ARTIFLEX implantation; Lateral** By Dr J.L. Güell

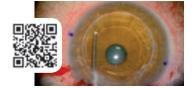

ARTISAN toric implantation; Step by Step By Dr J. L. Güell

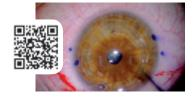

ARTIFLEX toric implantation; Step by Step By Dr J. L. Güell



Needle enclavation of the ARTIFLEX PIOL

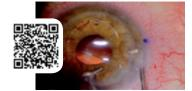

**ARTIFLEX Toric with VacuFix** By Dr. J. L. Güell

# Official ARTISAN & ARTIFLEX training courses

To obtain the best results with Artisan and Artiflex intra ocular lenses, OPHTEC continuously conducts specialized ArtiLens certification courses and wetlabs throughout the world. By providing lenses only to certified professionals, OPHTEC guarantees the constant high quality of the results with the product.

Please check www.ophtec.com for training courses or send an e-mail to training@ophtec.com.



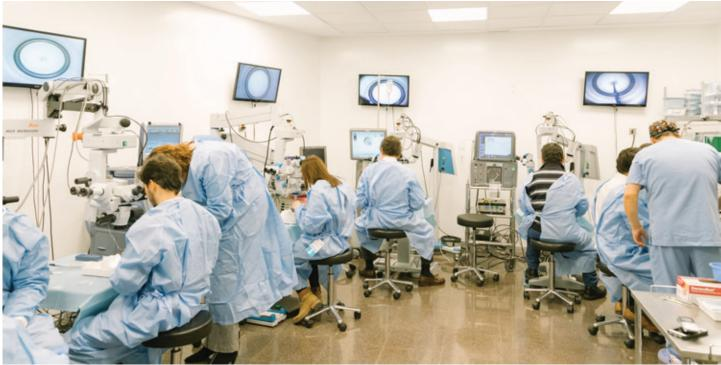

#### **OPHTEC BV**

P.O. Box 398 9700 AJ Groningen Schweitzerlaan 15 9728 NR Groningen The Netherlands

T: +31 50 525 1944 F: +31 50 525 4386 E: info@ophtec.com





www.ophtec.com

**OPHTEC BV** P.O. Box 398 | 9700 AJ Groningen | Schweitzerlaan 15 | 9728 NR Groningen | The Netherlands | T: +31 50 5251944 | F: +31 50 5254386 E: info@ophtec.com | Information on this document is subject to modification | ©2019 OPHTEC BV | L125-204-7